

FIG. 1

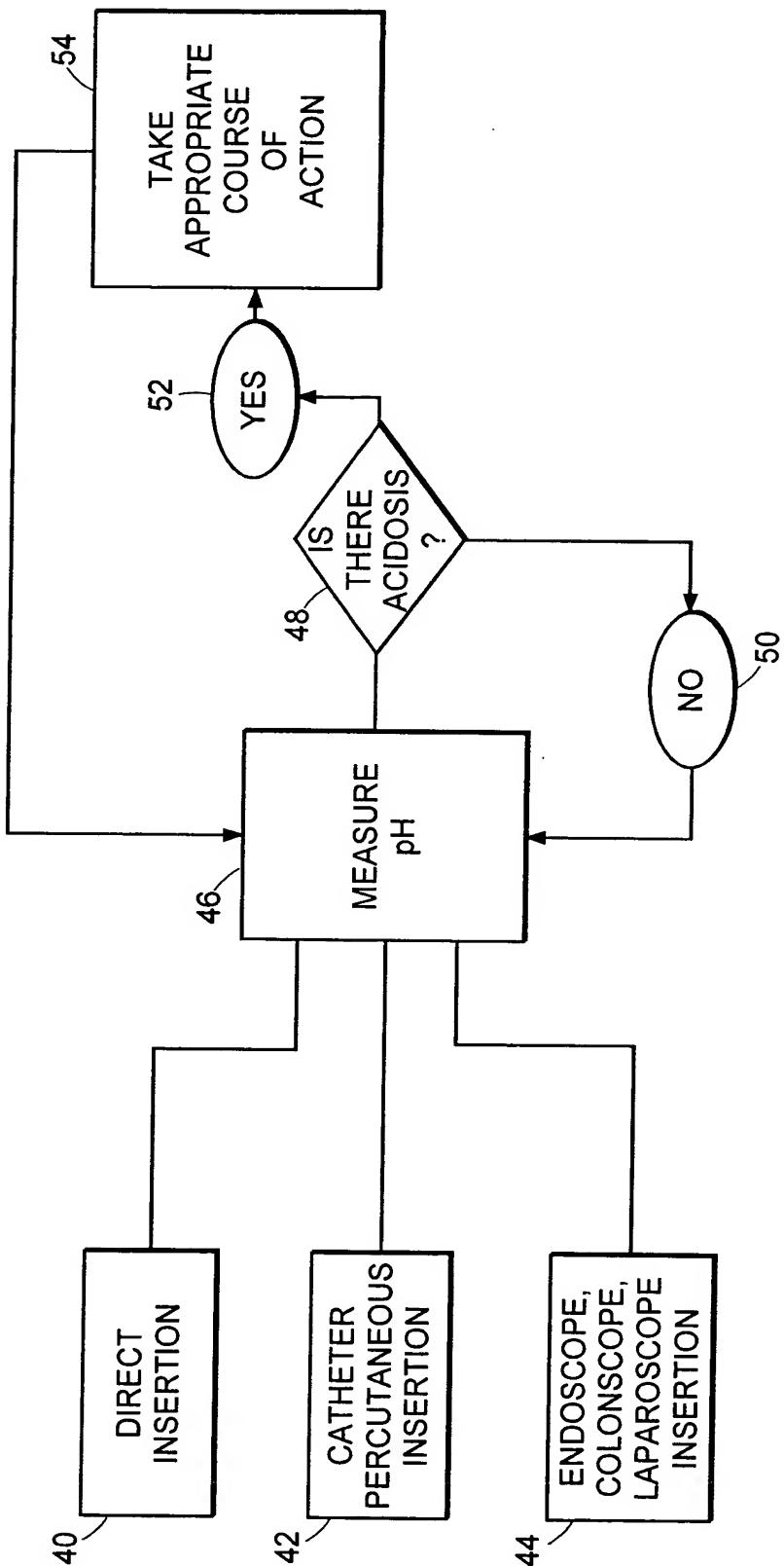

FIG. 2



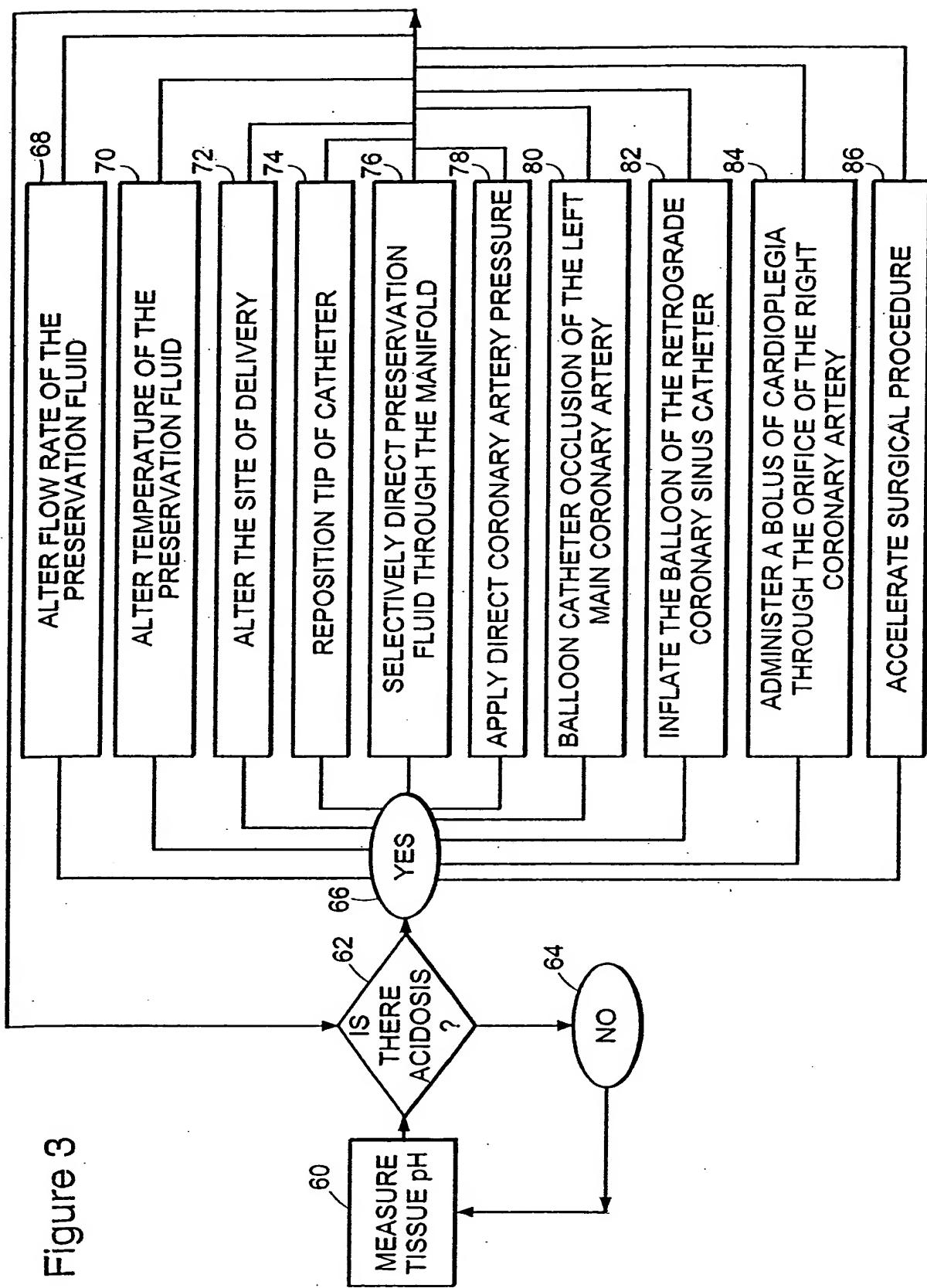

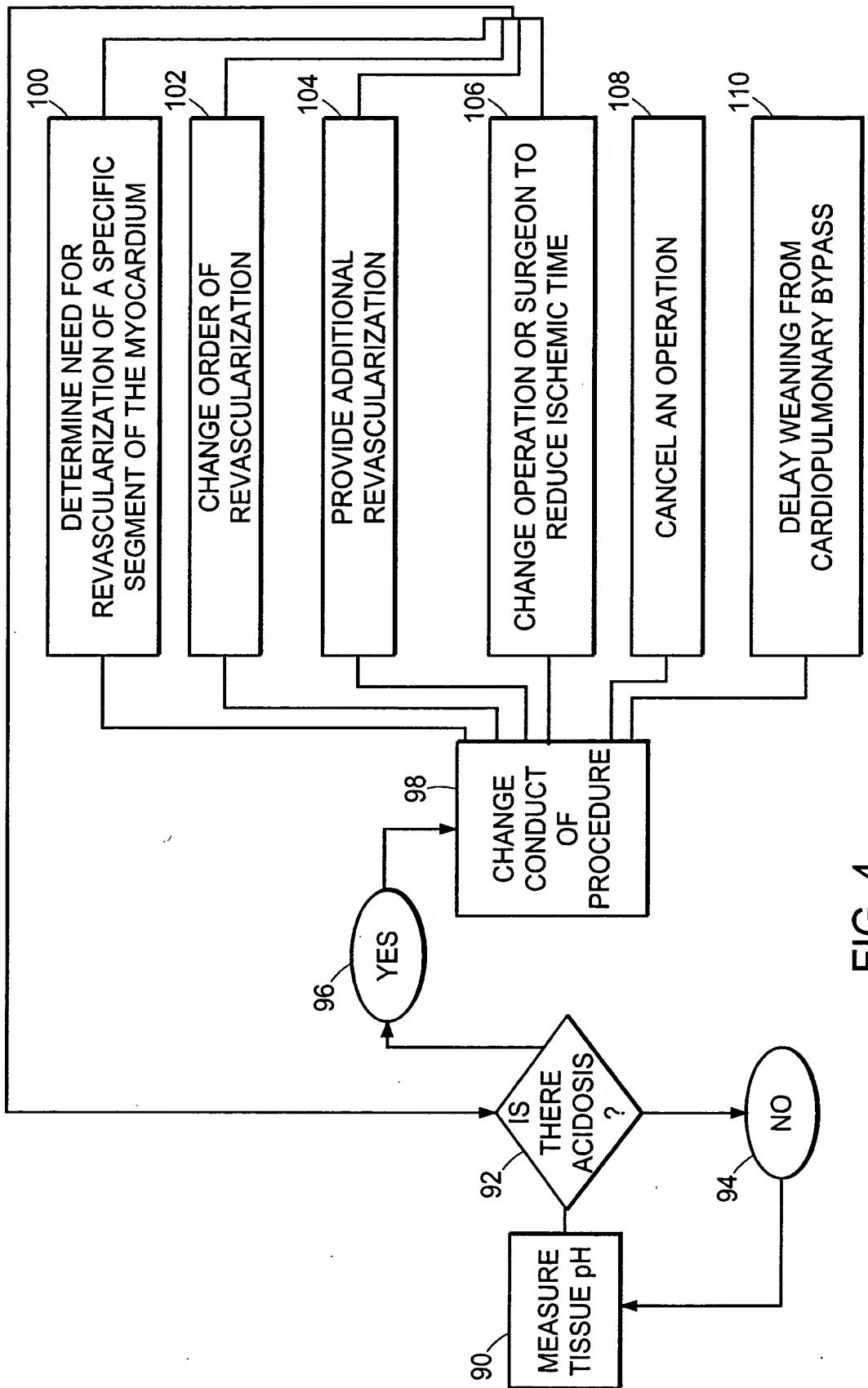

FIG. 4

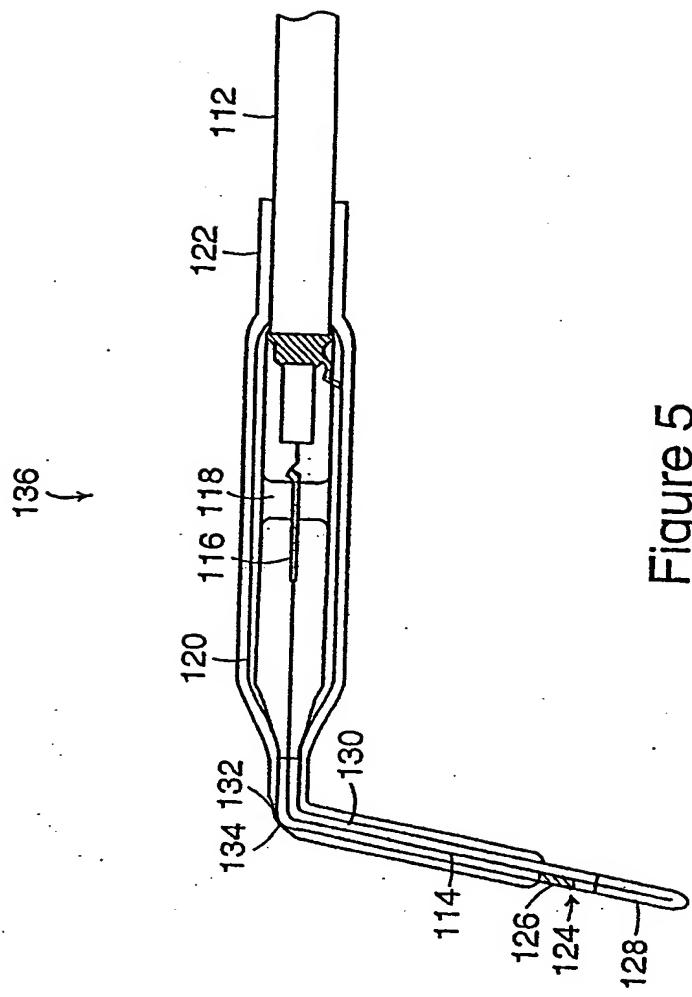

Figure 5



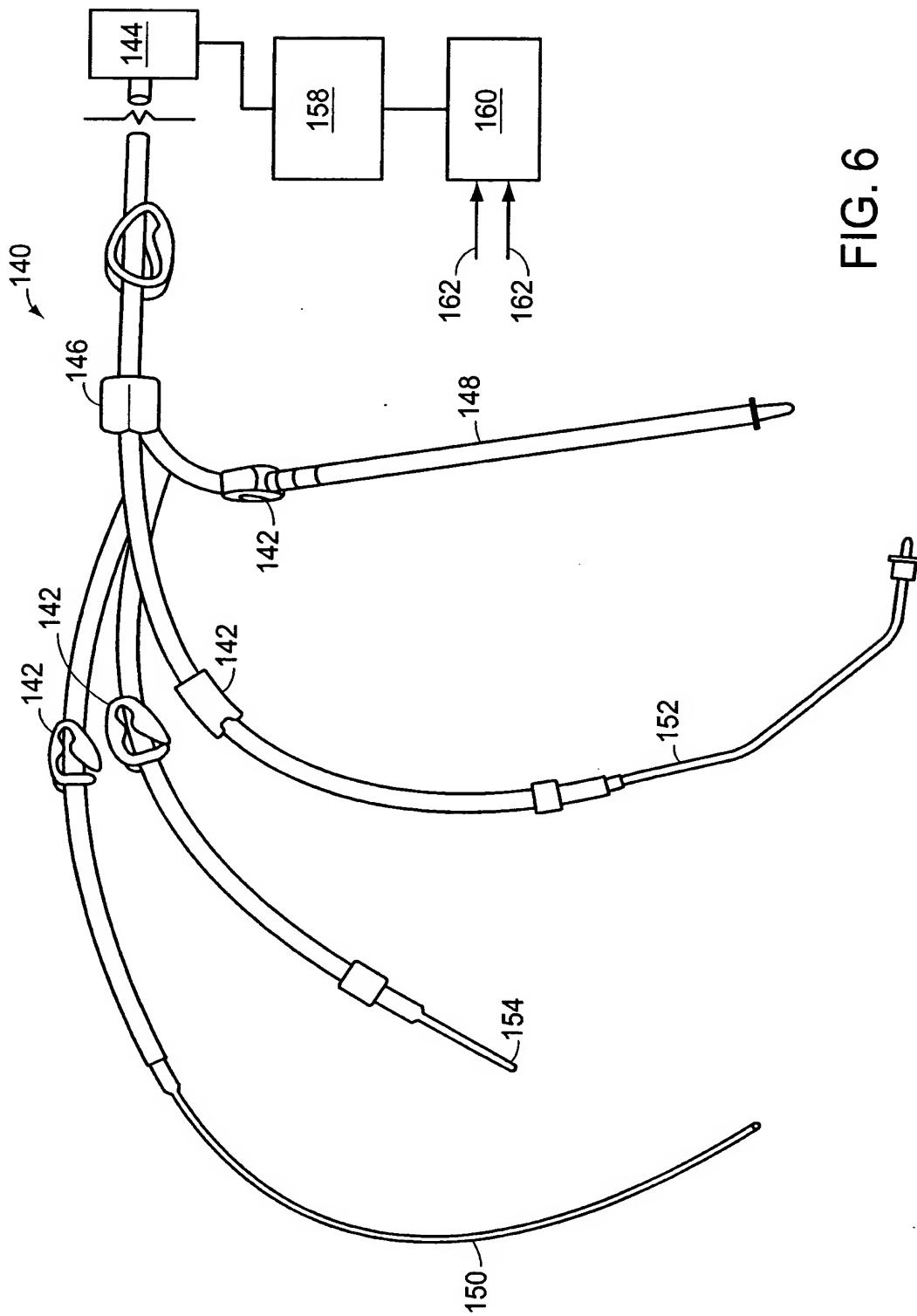

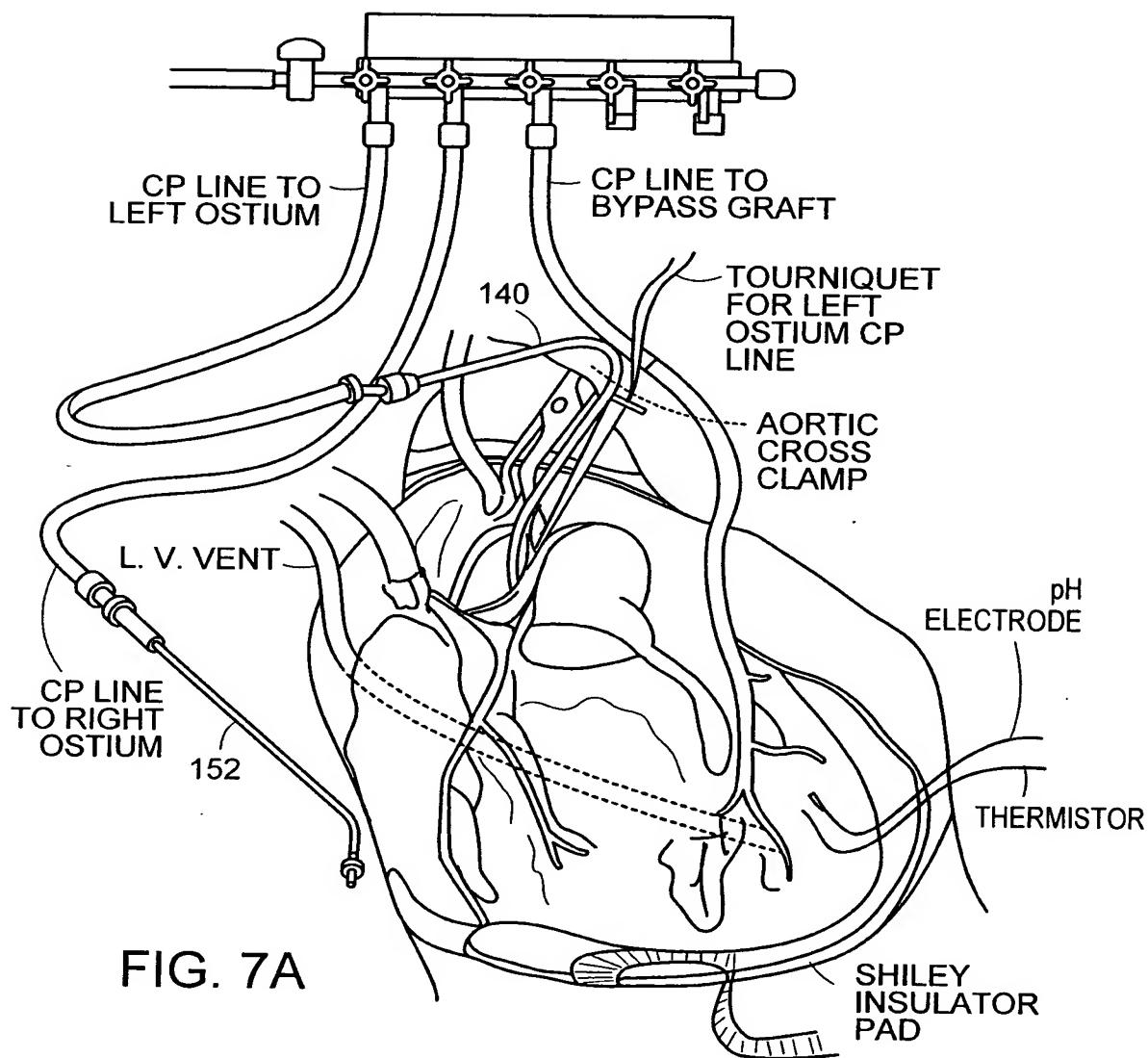

FIG. 7A



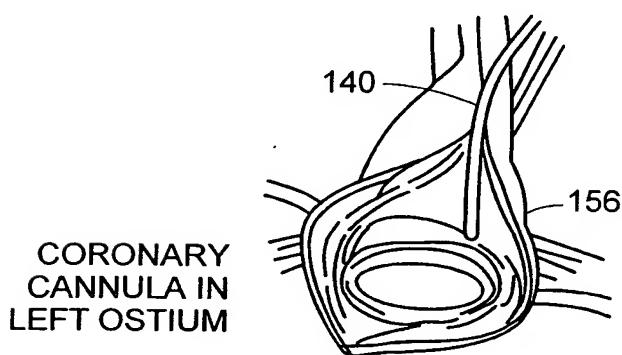

CORONARY
CANNULA IN
LEFT OSTIUM

FIG. 7B

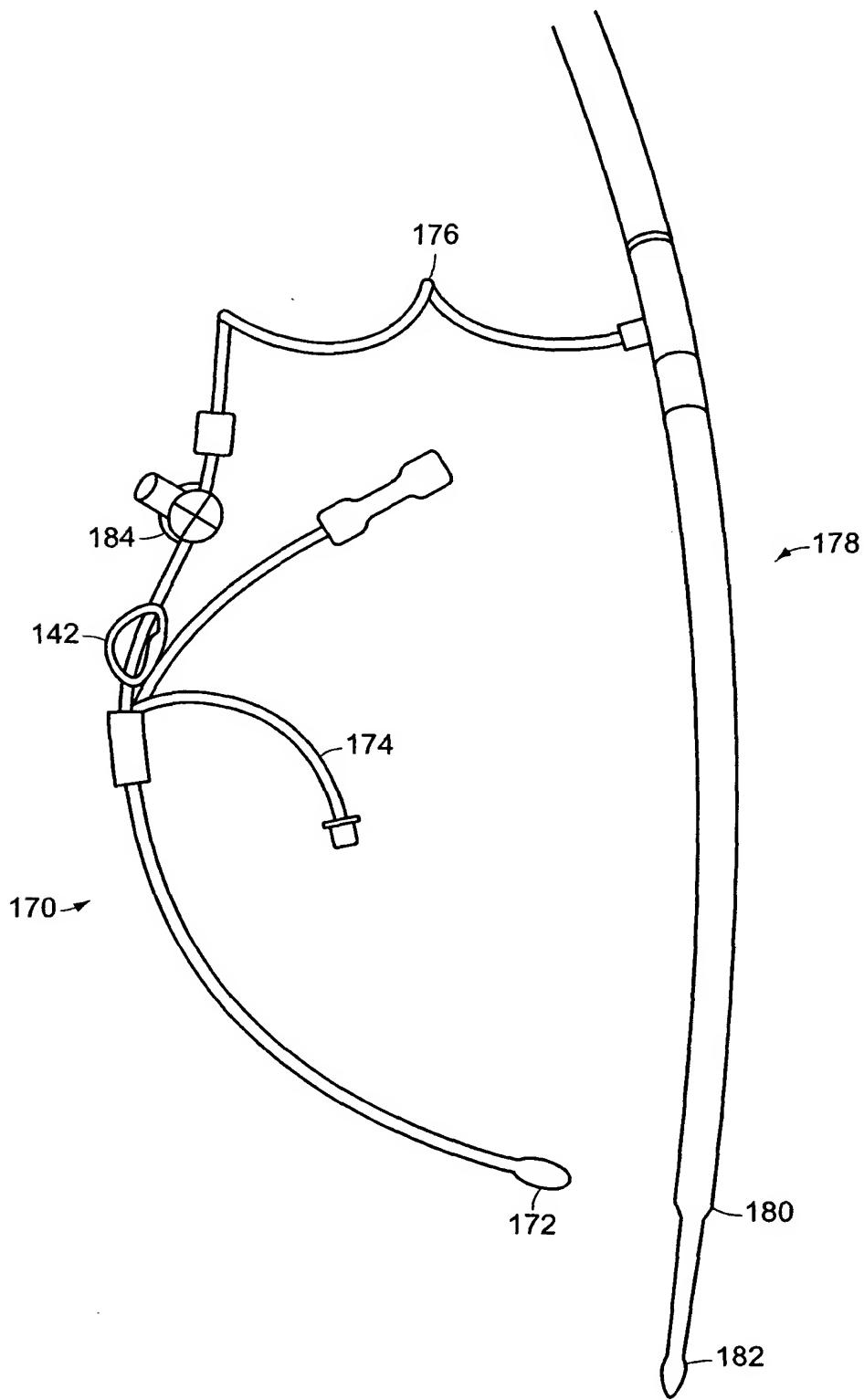

FIG. 8